# ATLAS OF CAT ANATOMY

SKELETON

By

DAVID B. HORSBURGH

and

JAMES P. HEATH

*School of Biological Sciences*
*Stanford University*

STANFORD UNIVERSITY PRESS
STANFORD, CALIFORNIA

LONDON: GEOFFREY CUMBERLEGE
OXFORD UNIVERSITY PRESS

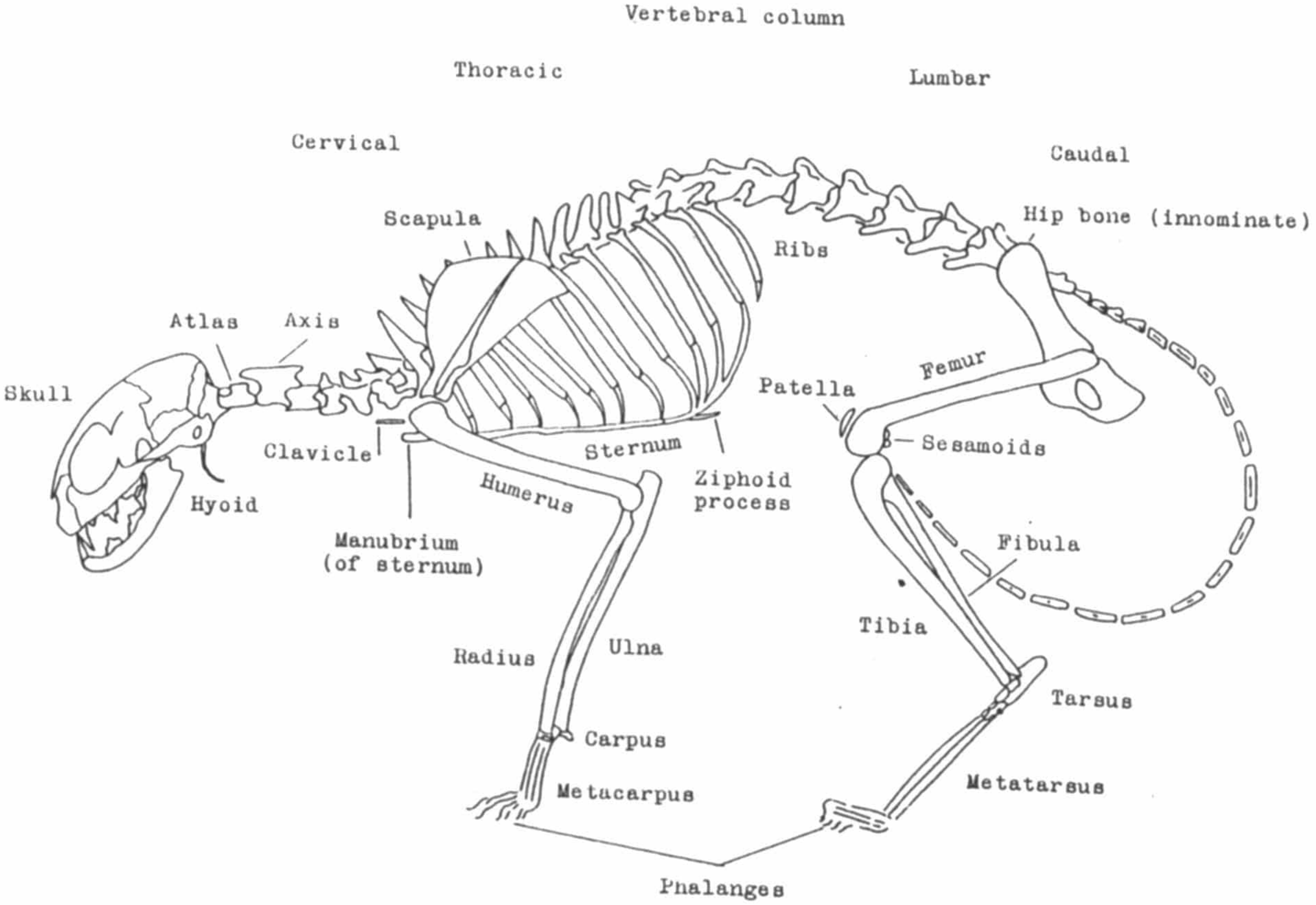


FIG. 1.—THE SKELETON, viewed from the left side

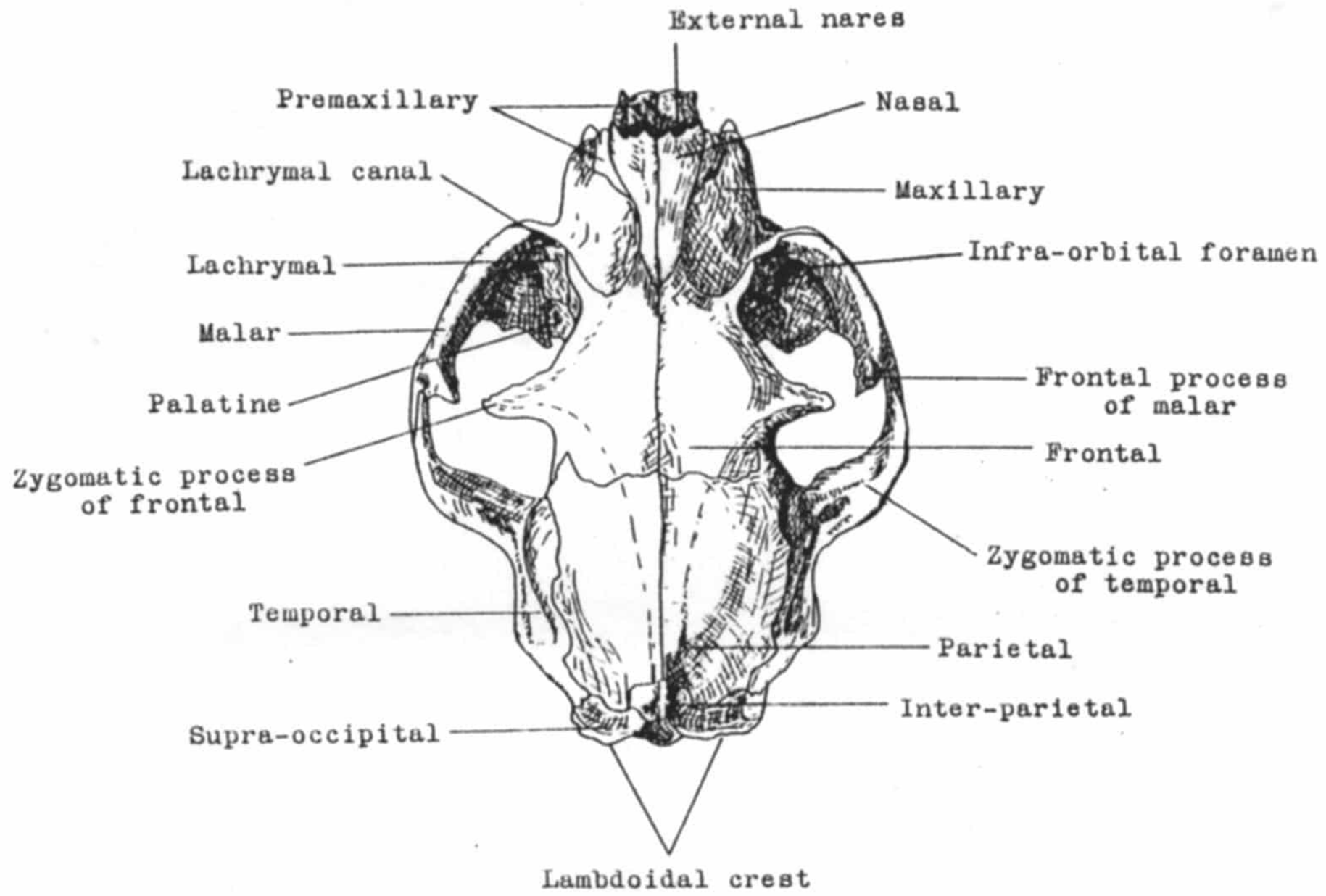


FIG. 2.—THE SKULL, dorsal view

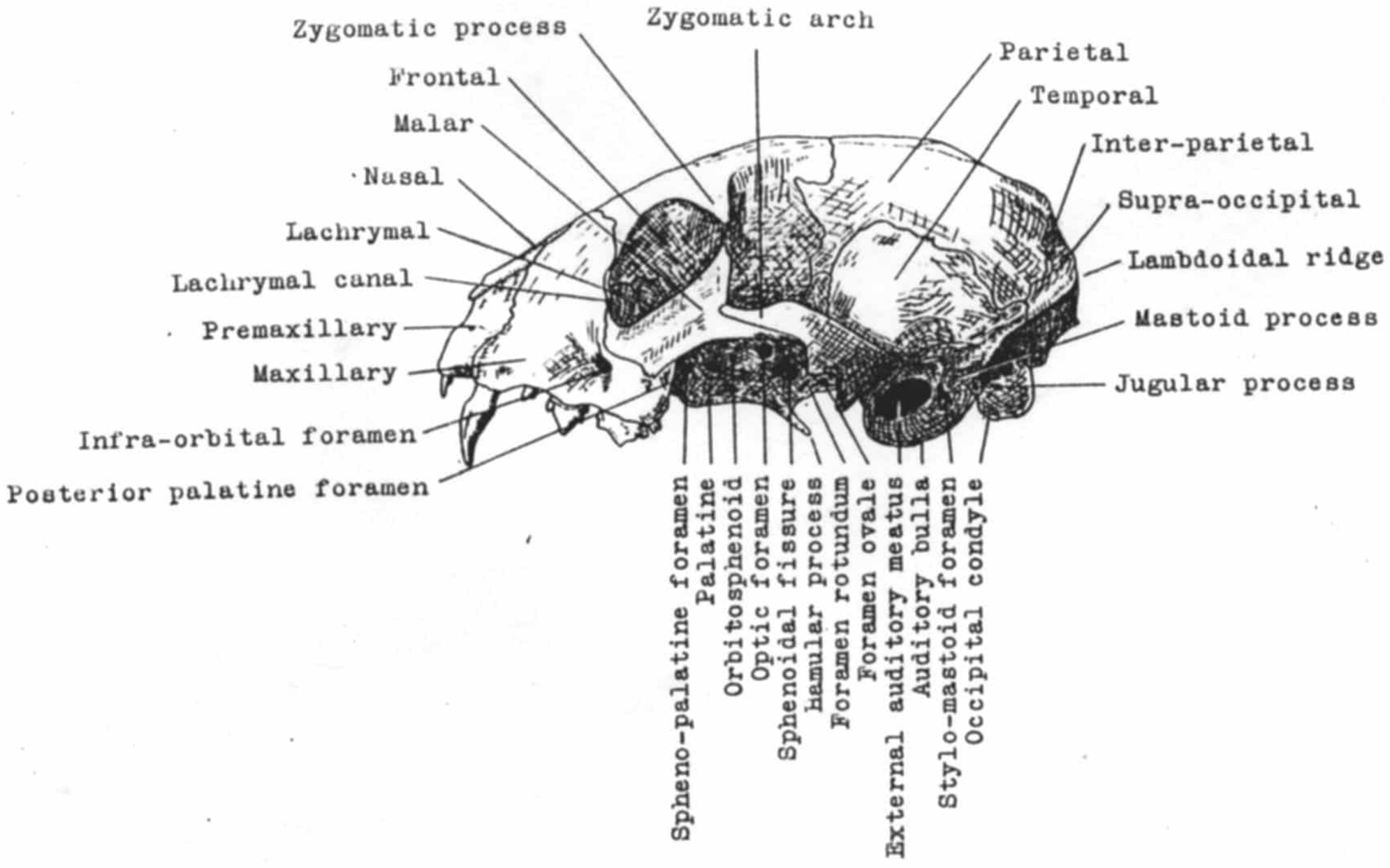


FIG. 3.—THE SKULL, lateral view

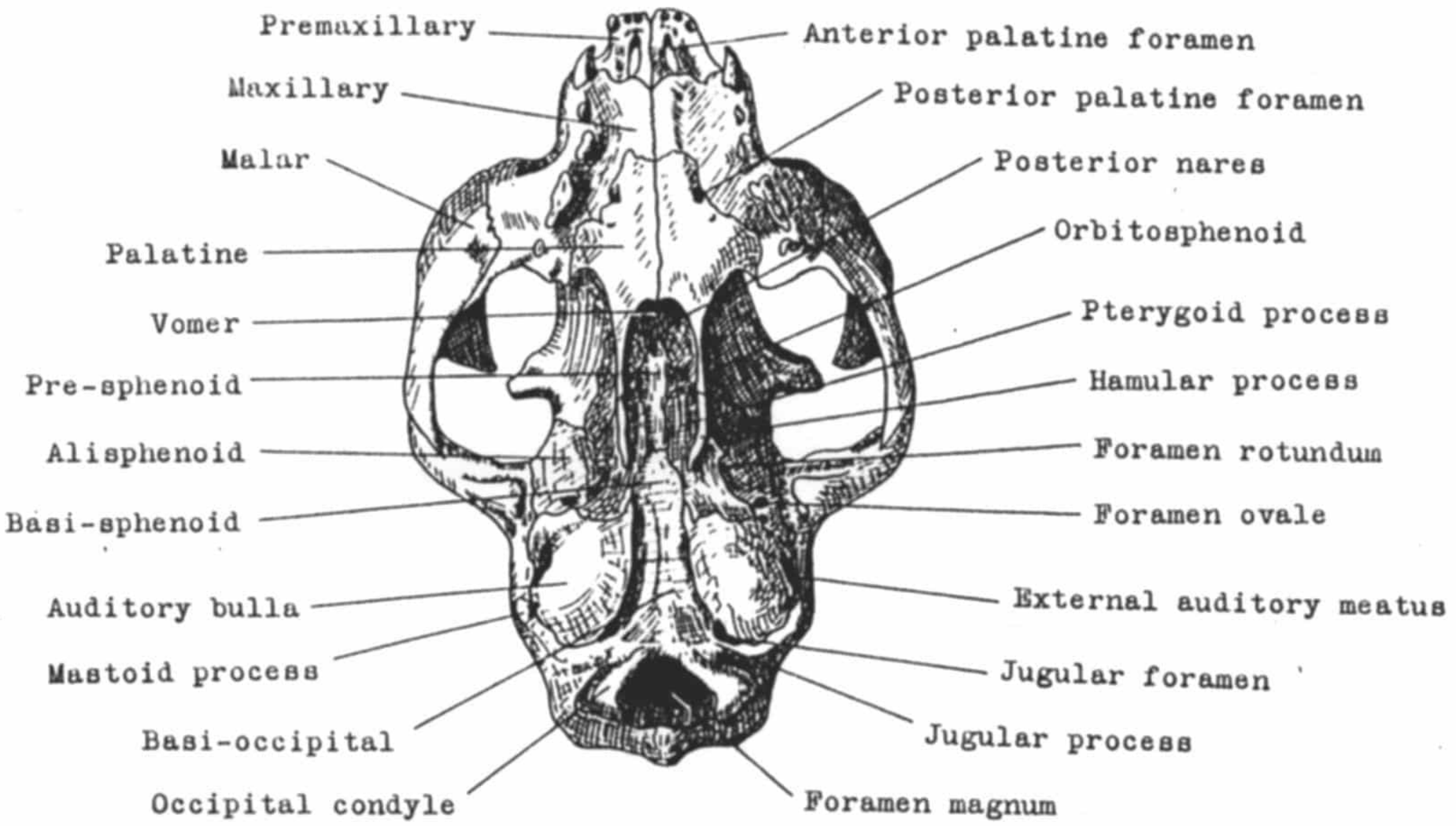


FIG. 4.—THE SKULL, ventral view

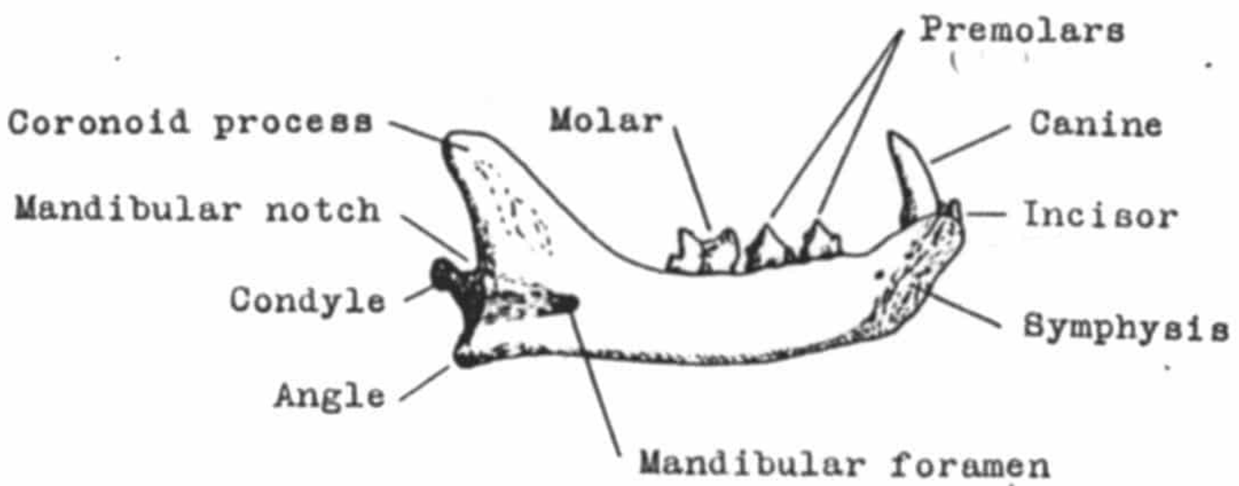


FIG. 5.—THE MANDIBLE (LOWER JAW), medial surface

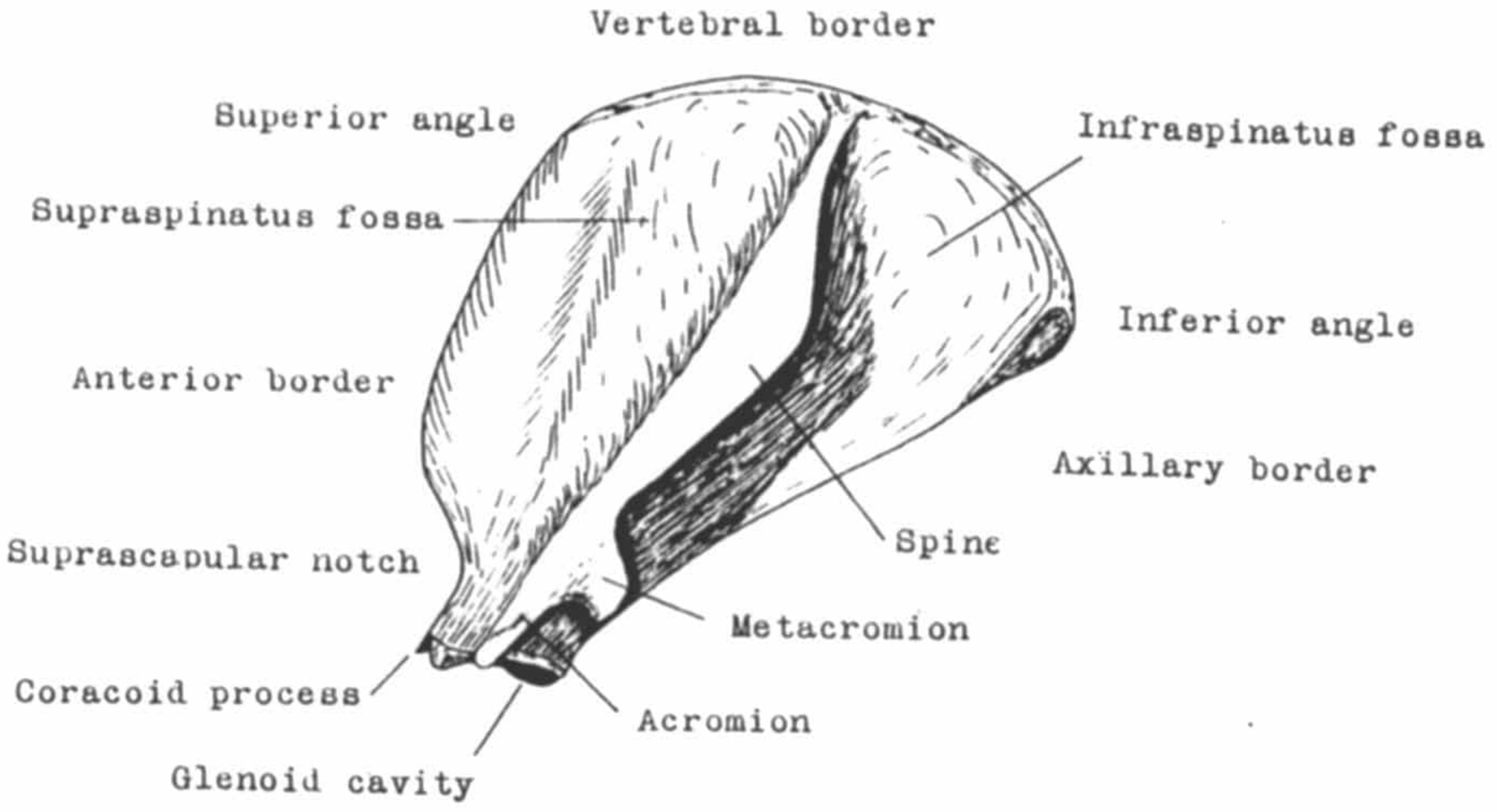


FIG. 6.—THE LEFT SCAPULA, lateral surface

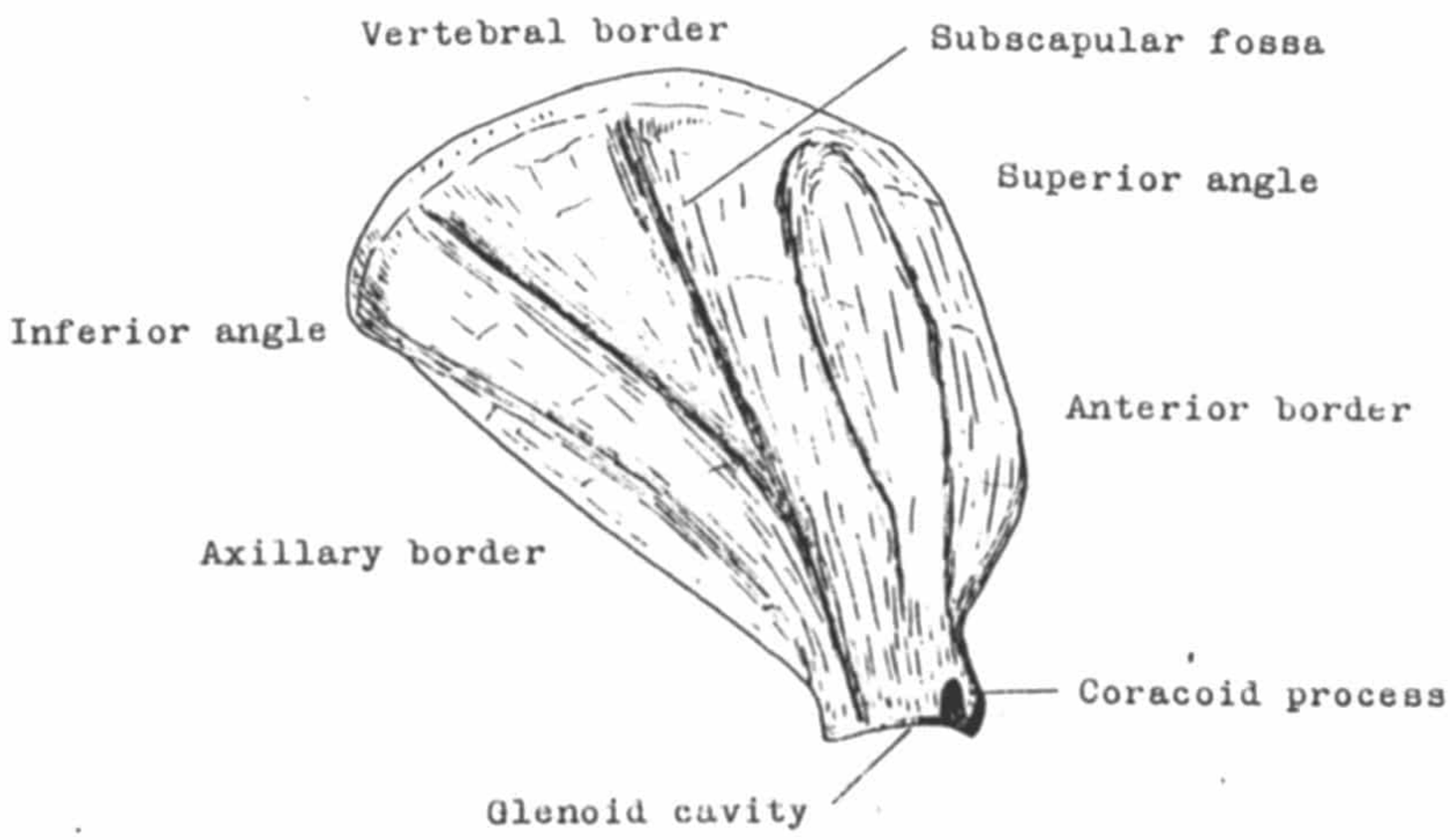


FIG. 7.—THE LEFT SCAPULA, medial surface

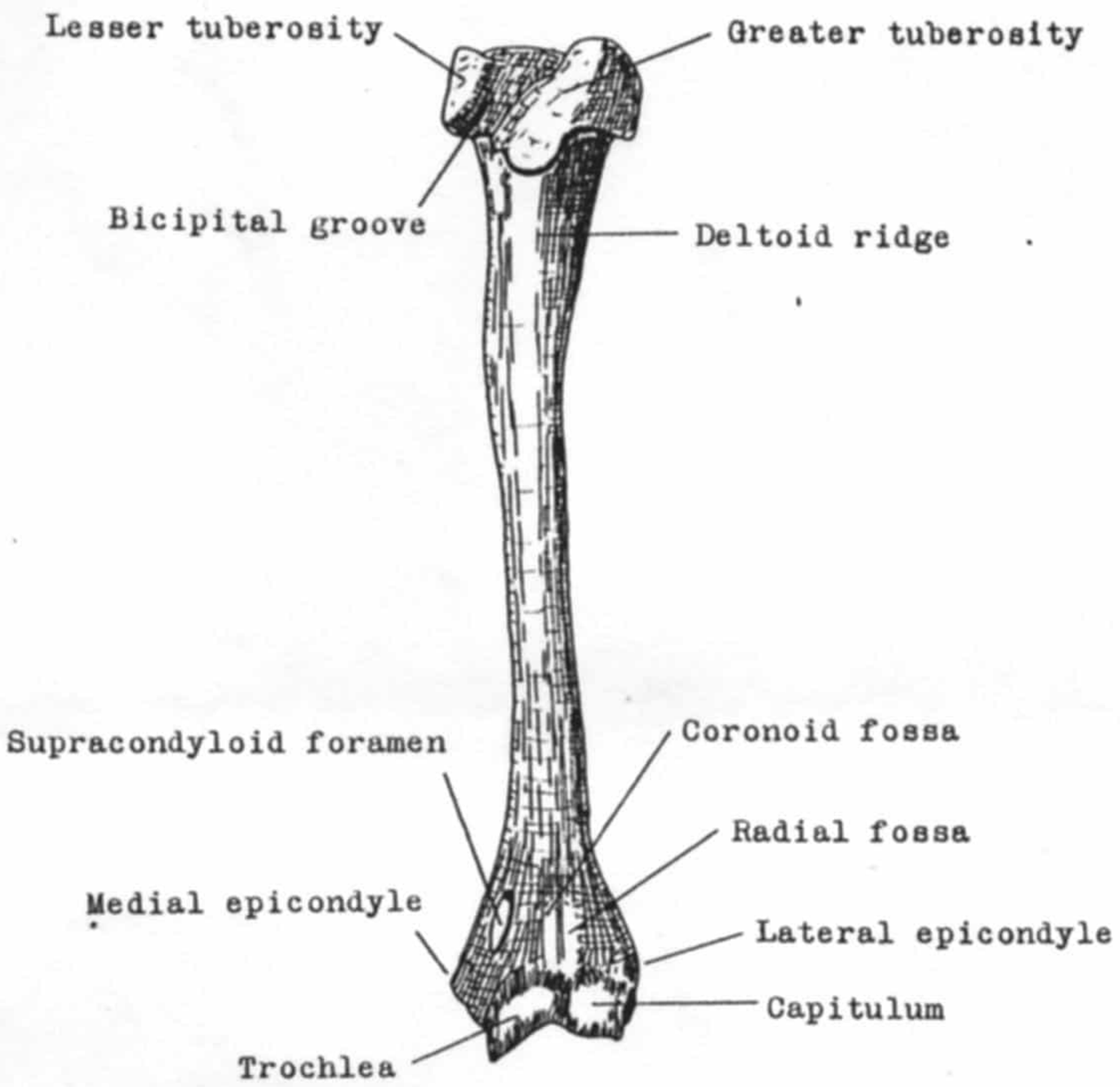


FIG. 8.—THE LEFT HUMERUS, anterior surface

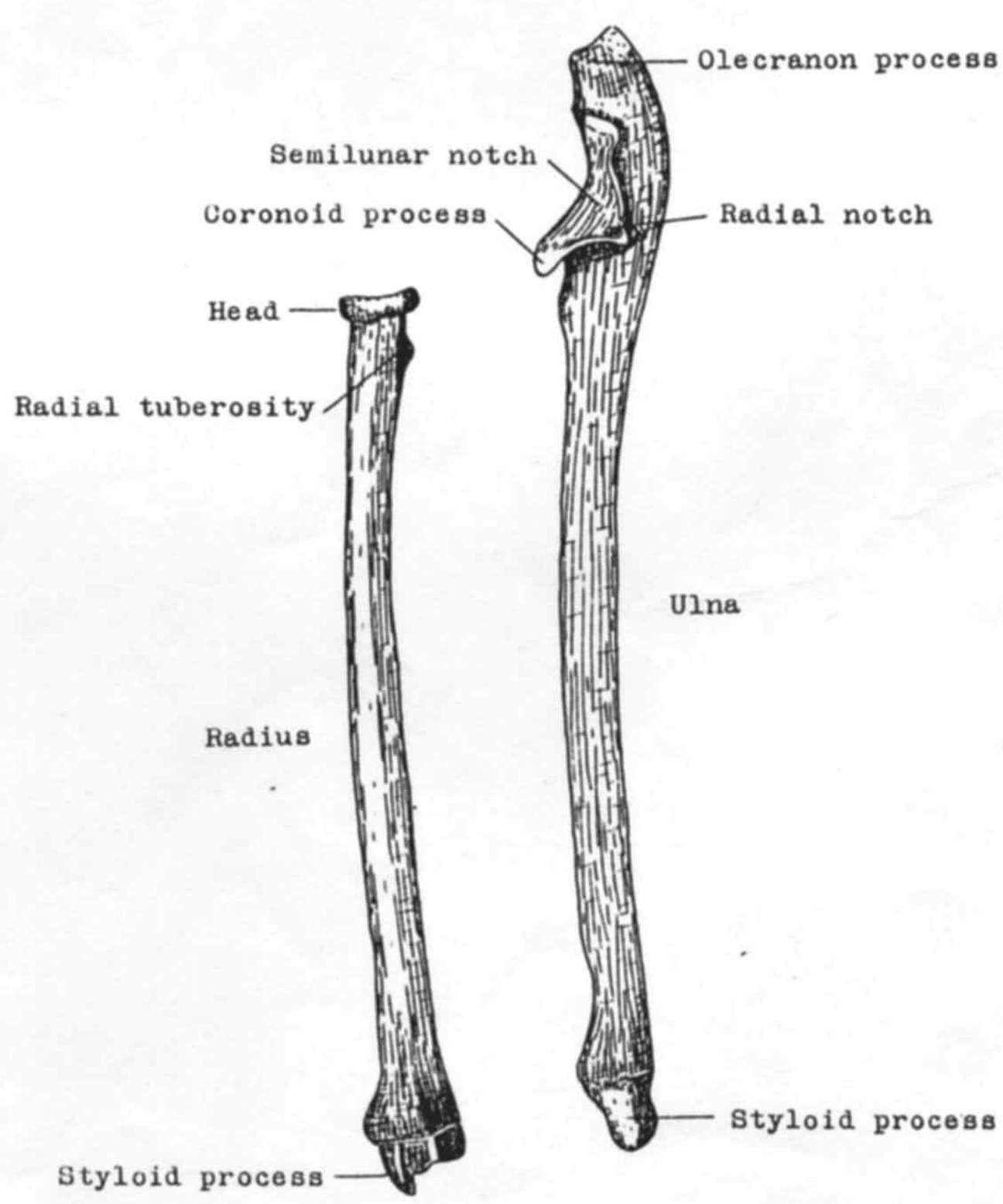


FIG. 9.—BONES OF THE FOREARM, the radius and ulna, lateral view

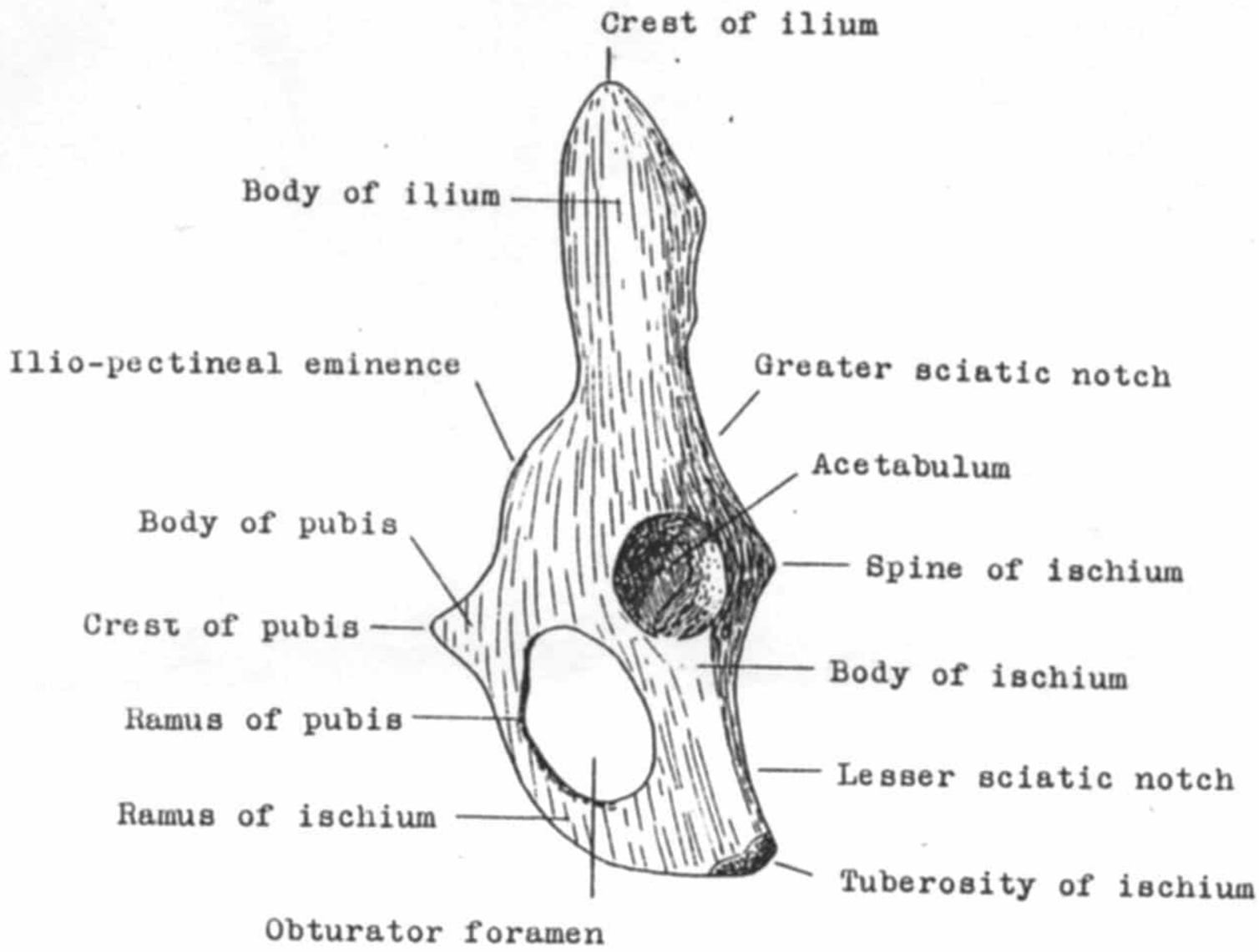


FIG. 10.—THE LEFT HIP BONE (INNOMINATE BONE), lateral surface

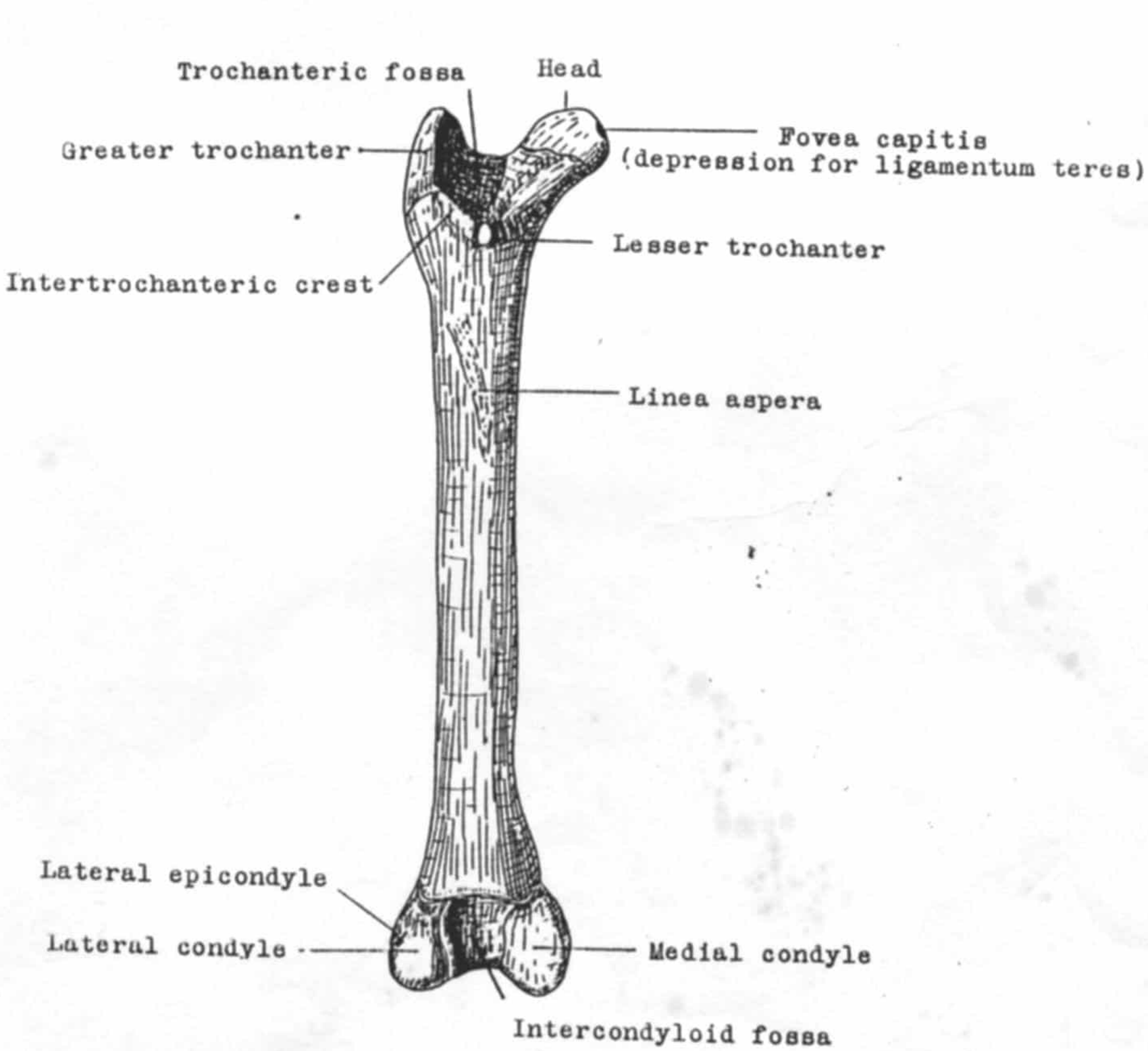


FIG. 11.—THE LEFT FEMUR, posterior surface